



OPPORTUNISTIC INFECTIONS

Dr. Dennis Rubel

Medical Director,
Themba Lethu Clinic
Right To Care



OPPORTUNISTIC

"the art, policy, or practice of taking advantage of opportunities or circumstances often with little regard for principles or consequences"



THE 5 MOST IMPORTANT OIs

1. TB
2. TB
3. TB
4. TB
5. TB

Most Common HIV-Related Conditions Globally

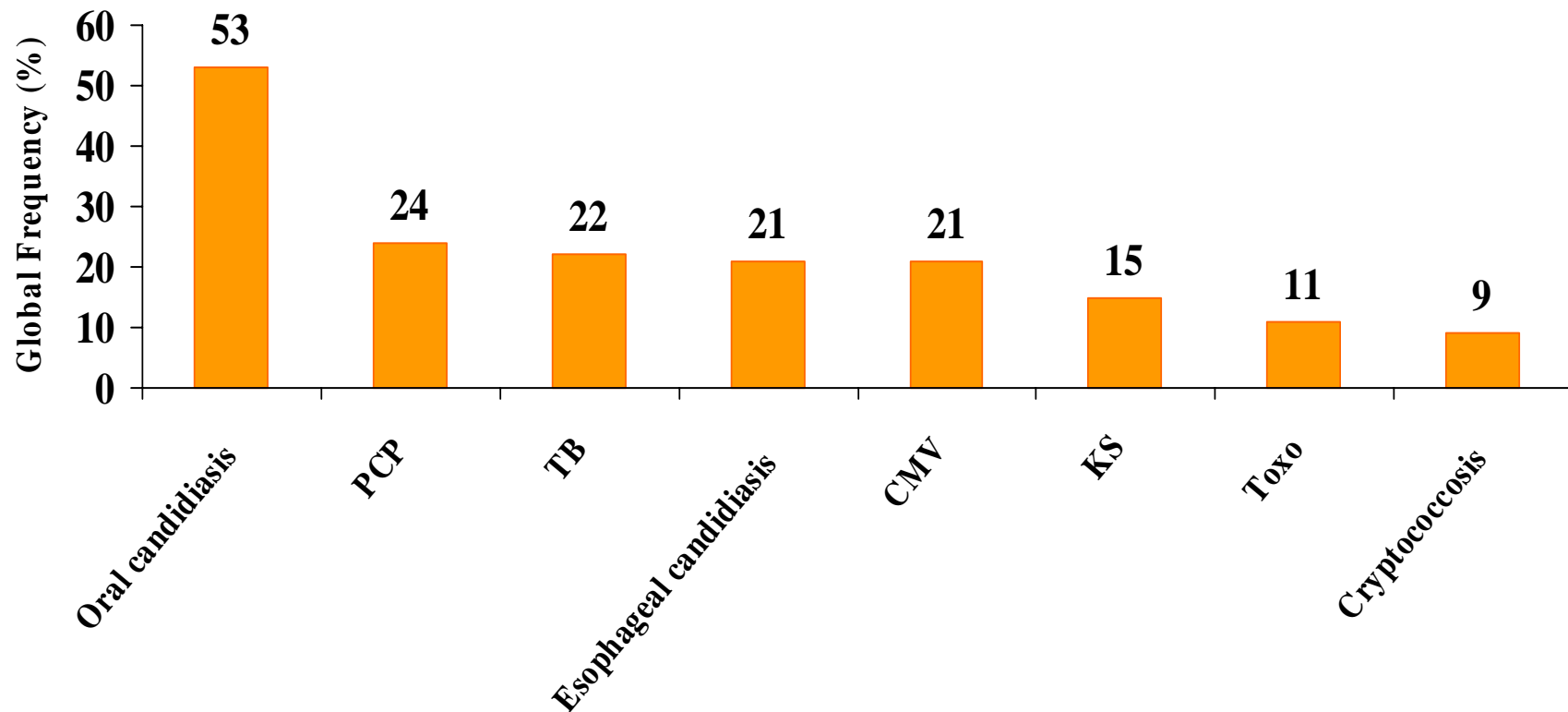

Distribution of complications associated with HIV/AIDS in medical wards at KEH in 2000



Tuberculosis	1582	46.9 %
○ pulmonary	1362	
○ meningitis	163	
○ pericardial	57	
Enteritis	423	12.5 %
Oral candidiasis	409	12.1 %
Bacterial pneumonia	364	10.8 %
Pneumocystis pneumonia	171	5.1 %
Cryptococcal meningitis	156	4.6 %
Pancytopenia	49	1.4 %
HIVAN (Nephropathy)	51	1.5 %
Kaposi's sarcoma	49	1.4 %

Impact of HAART on mortality in USA

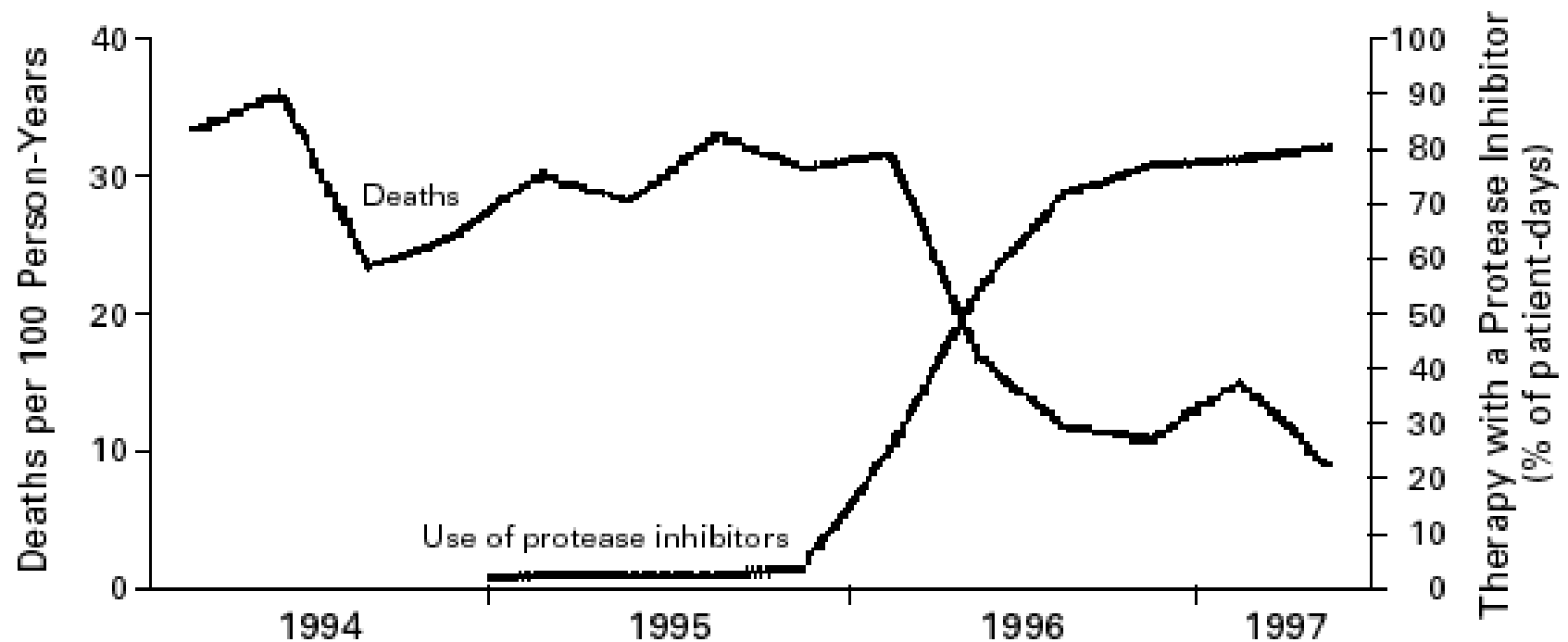

Palella et al , NEJM 1998

16/2/06

dennis rubel RTC

Impact of HAART on OI morbidity in USA



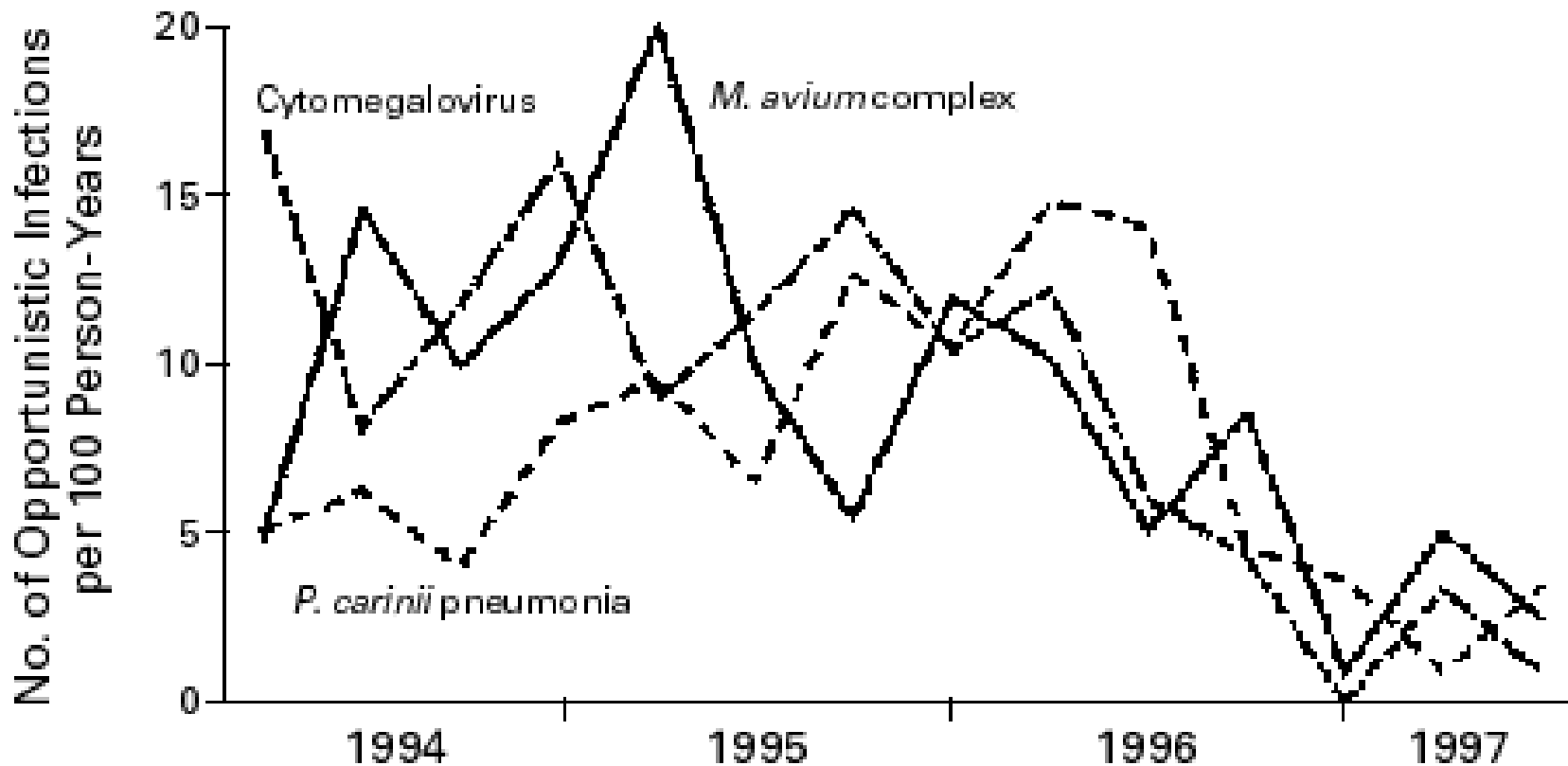

Palella et al , NEJM 1998
16/2/06

dennis rubel RTC

Natural History of HIV Infection





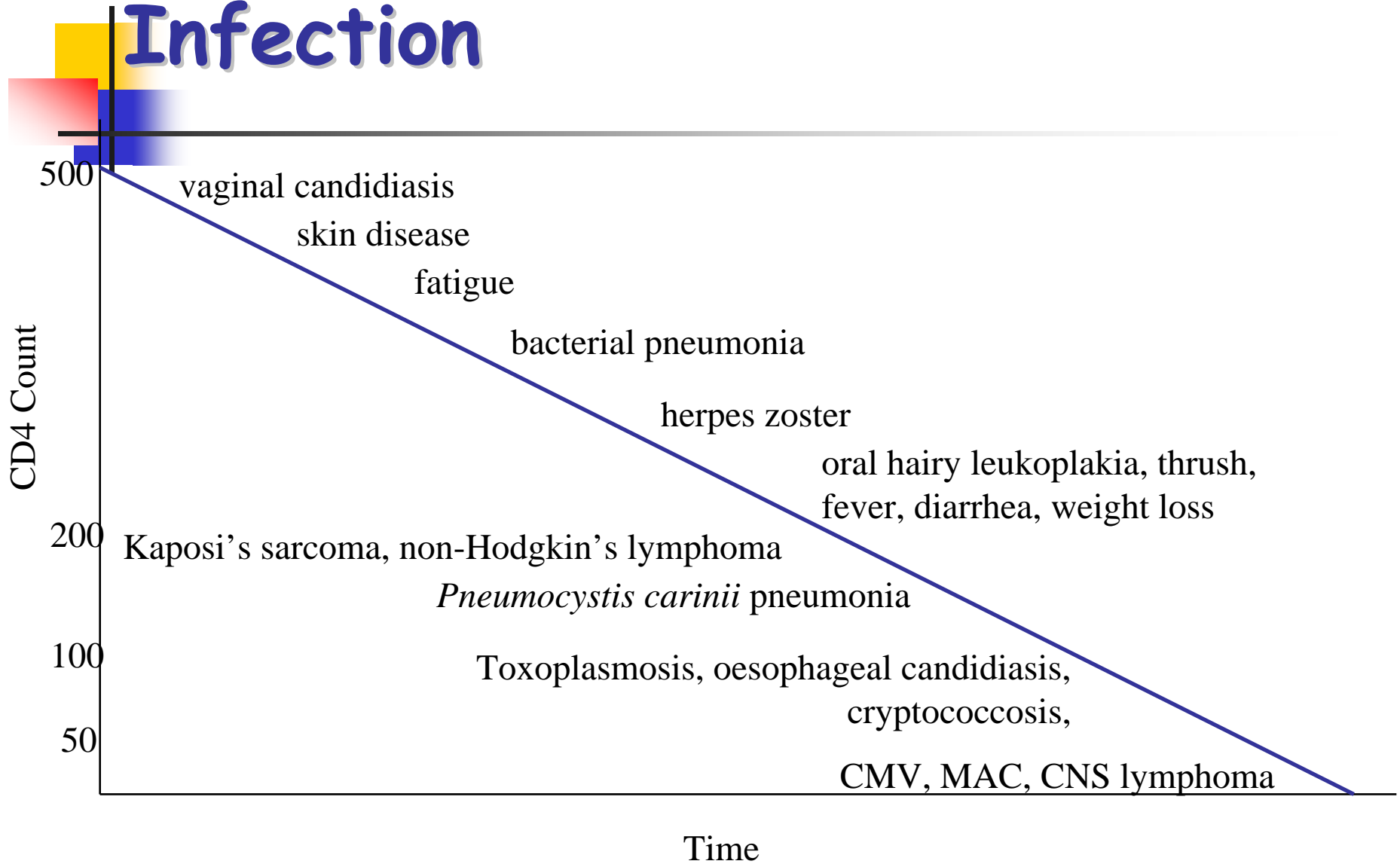

Candidiasis

- Almost exclusively mucosal
- Oropharyngeal candidiasis occurs in 74% of HIV-infected patients
- 1/3 recurrent; more severe as immunodeficiency advances
- Oesophageal involvement is reported in 20 to 40% of all AIDS patients



Diagnosis of candidiasis

- Fungal cultures rarely required
- Scraping of a lesion: characteristic spherical budding yeasts and pseudohyphae (KOH preparation or gram stain)

Diagnosis of candidiasis



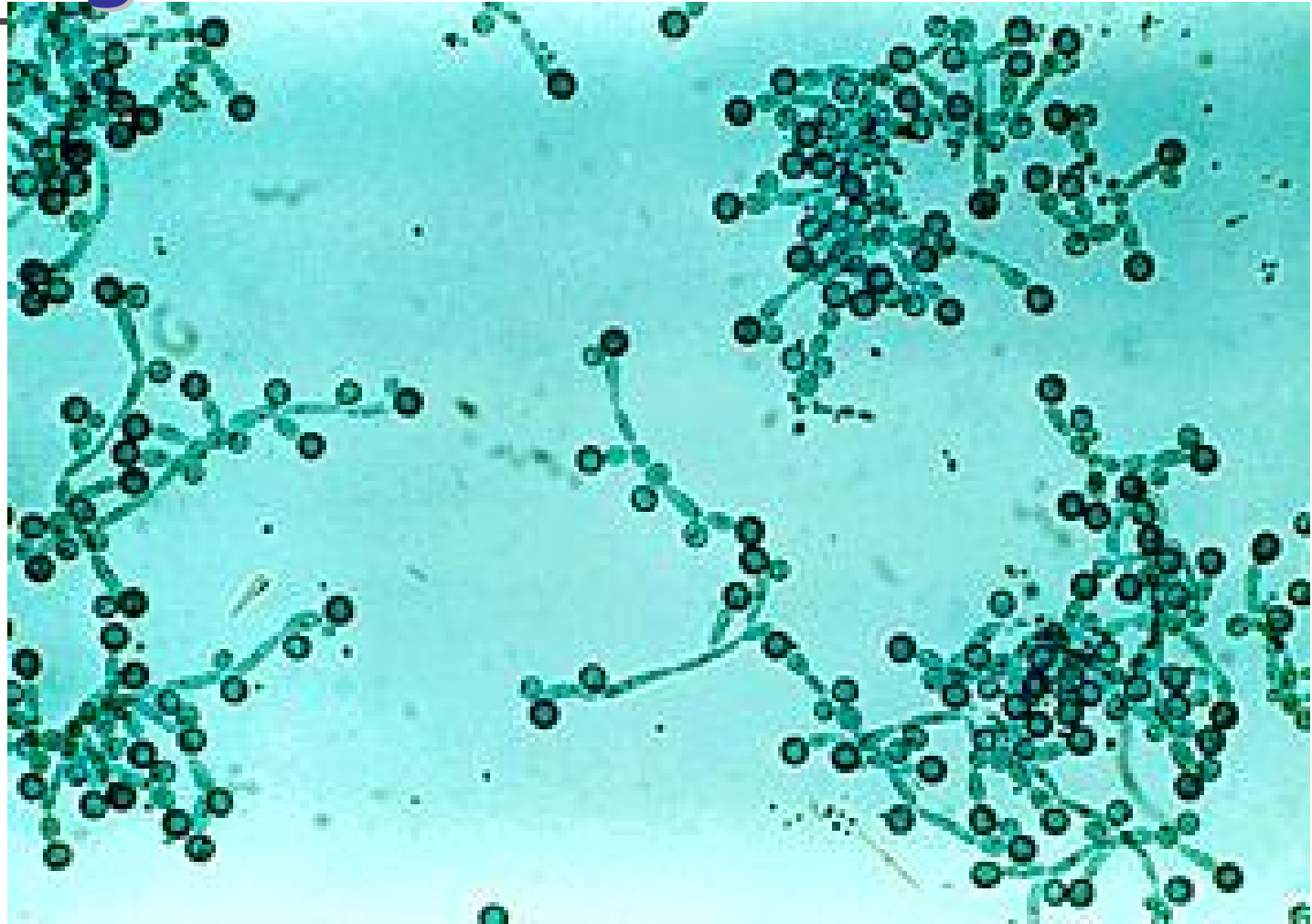

16/2/06

dennis rubel RTC



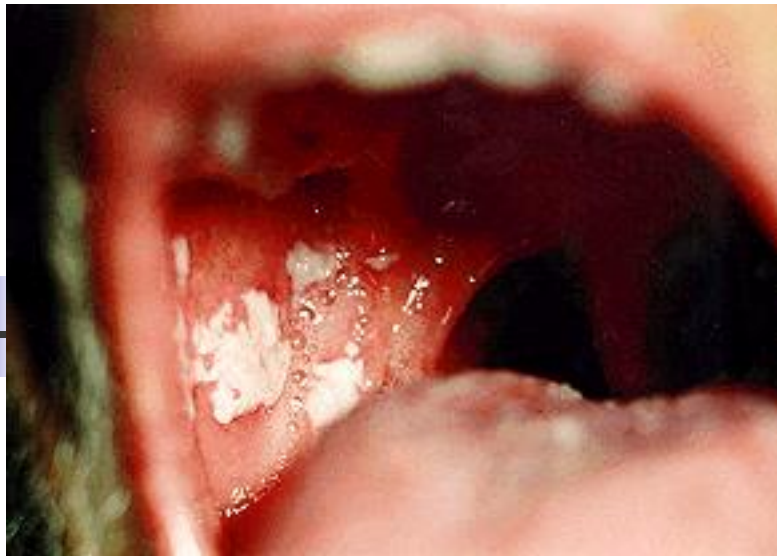

Pseudomembranous
(thrush) type

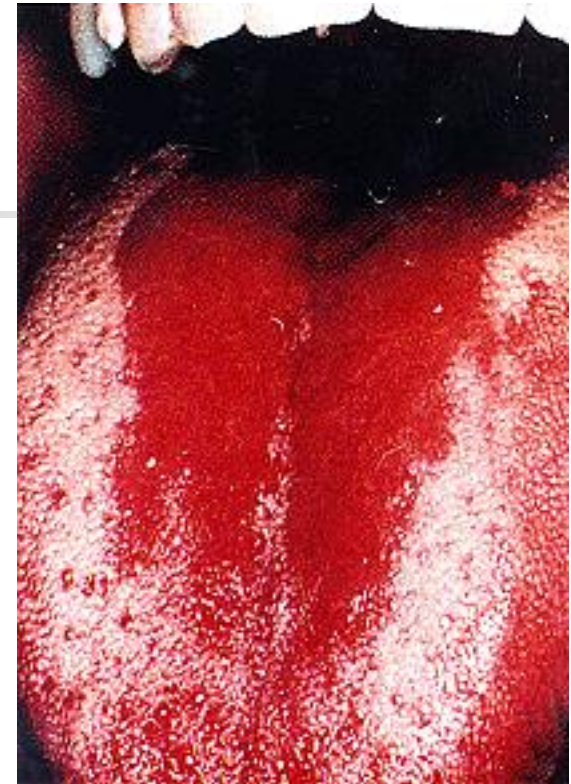

Erythematous
(atrophic) type



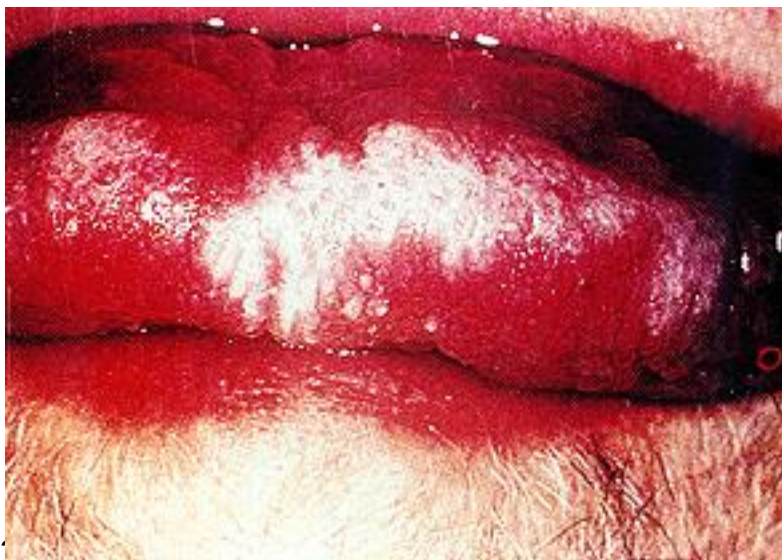

Hypertrophic type

Oropharyngeal Candidiasis



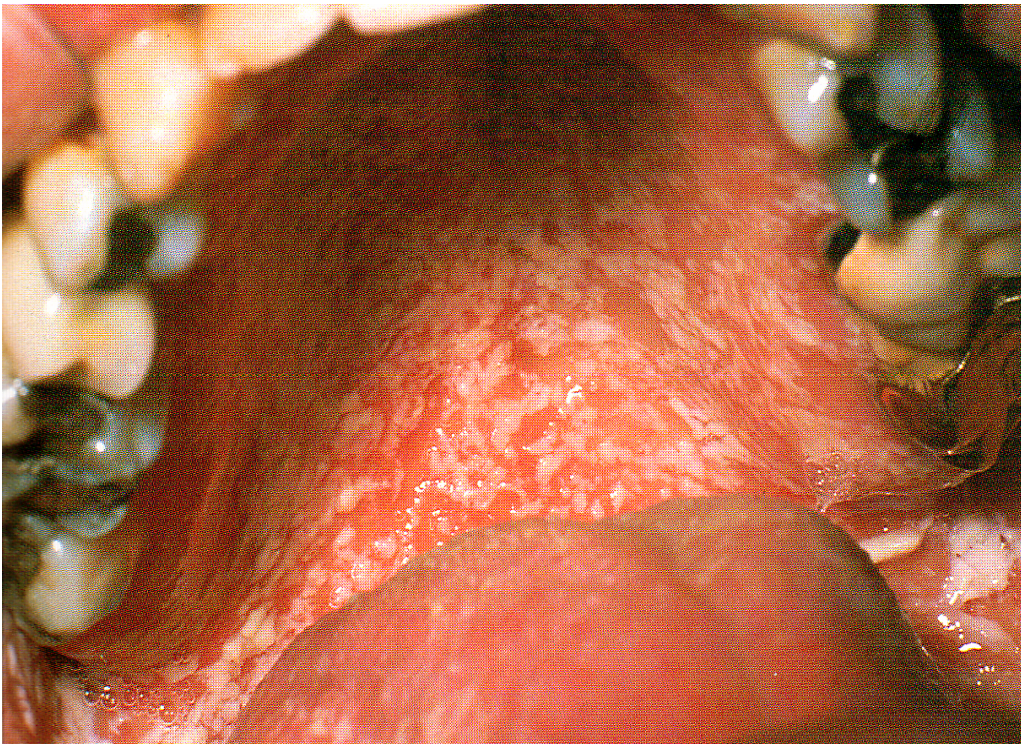

Pseudomembranous
candidiasis (thrush)

16/2/06



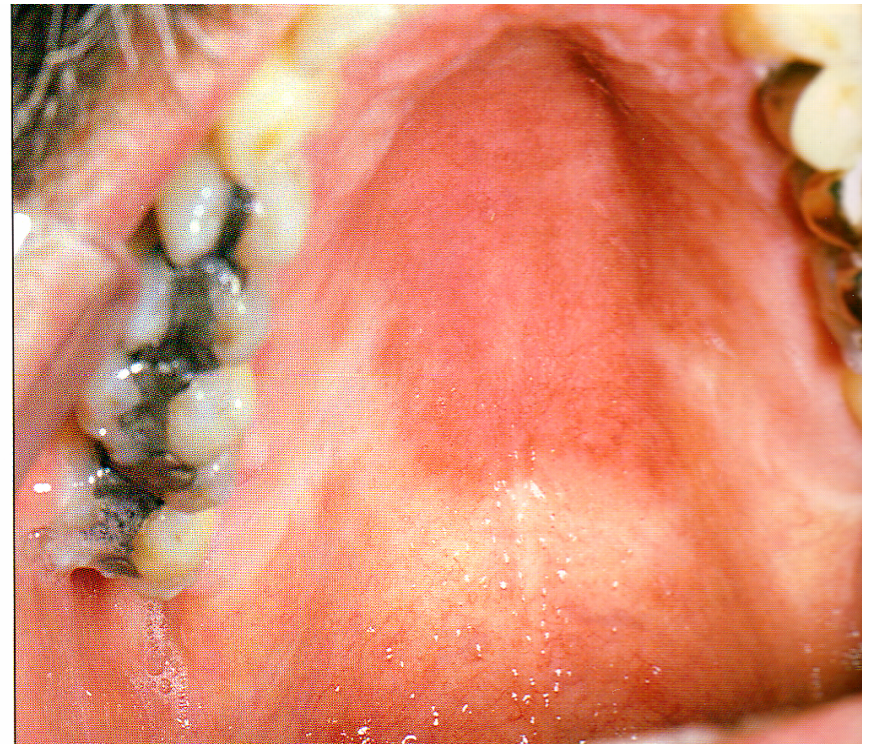

Erythematous candidiasis

dennis rubel RTC



Clinical features of oral candidiasis

- Most patients are symptomatic and may complain of some oral discomfort
- 4 forms of oral lesions:
 - pseudomembranous
 - erythematous (or atrophic)
 - hypertrophic
 - angular cheilitis



Clinical features of oesophageal candidiasis

- Dysphagia or odynophagia
- Oesophageal lesions: pseudomembranes, erosions, and ulcers
- Visible oral candidiasis + oesophageal symptoms = oesophageal involvement



Clinical features of oesophageal candidiasis

- Treat empirically with antifungal therapy
- Endoscopy reserved for:
 - those patients who fail to respond
 - to evaluate for the presence of other diagnoses (e.g. HSV or CMV esophagitis, idiopathic ulceration)

Oesophageal Candidiasis - Initial Infection

- *Preferred*

- **Fluconazole** (200mg/d po up to 400mg po/d)
- Fluconazole clinically superior to ketoconazole
- Treat for 2 wks





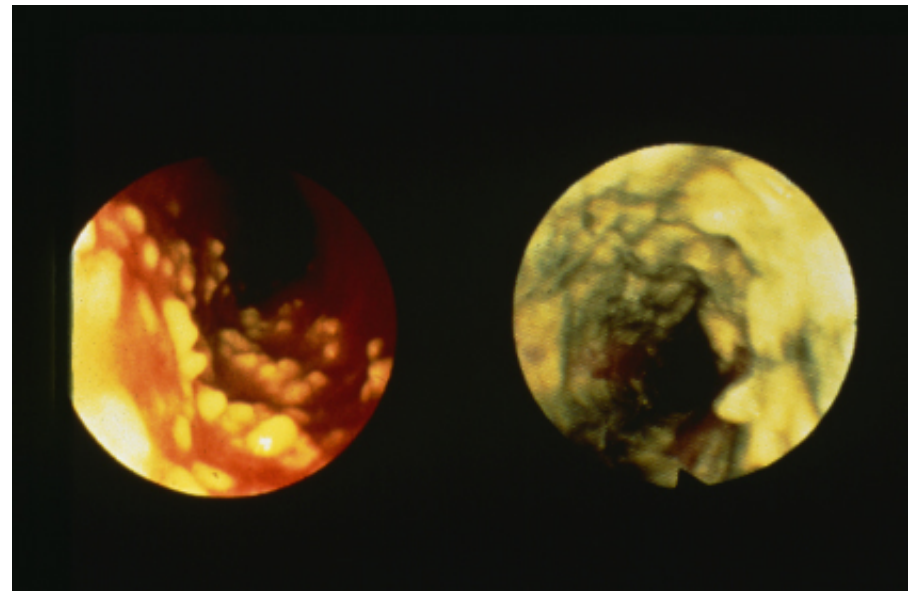

Clinical features of vaginal candidiasis

- Most patients present with vaginal itching, burning or pain and vaginal discharge
- Examination of the vaginal cavity reveals thrush, identical to that seen in the oropharynx



Treatment of vulvovaginal candidiasis

- Initial episodes are managed readily with topical therapy (clotrimazole, miconazole, or butoconazole)
- Systemic therapy is rarely needed for uncomplicated cases
- Fluconazole single dose of 150 mg orally is an alternative



Cryptococcal Meningitis

- Cryptococcal meningitis has become the commonest cause of meningitis in adults in many African settings
- Prognosis without treatment is poor and even with anti-fungal treatment mortality remains substantial.
- ARV treatment is essential in altering the risk profile



Cryptococcosis

- Virtually all HIV-associated infection is caused by *C. neoformans* var. *neoformans* (serotypes A and D)
- Most cases are seen in patients with $CD4 < 50 \text{ cells/mm}^3$
- acute primary infection vs. reactivation of previously dormant disease?

Clinical features of cryptococcosis



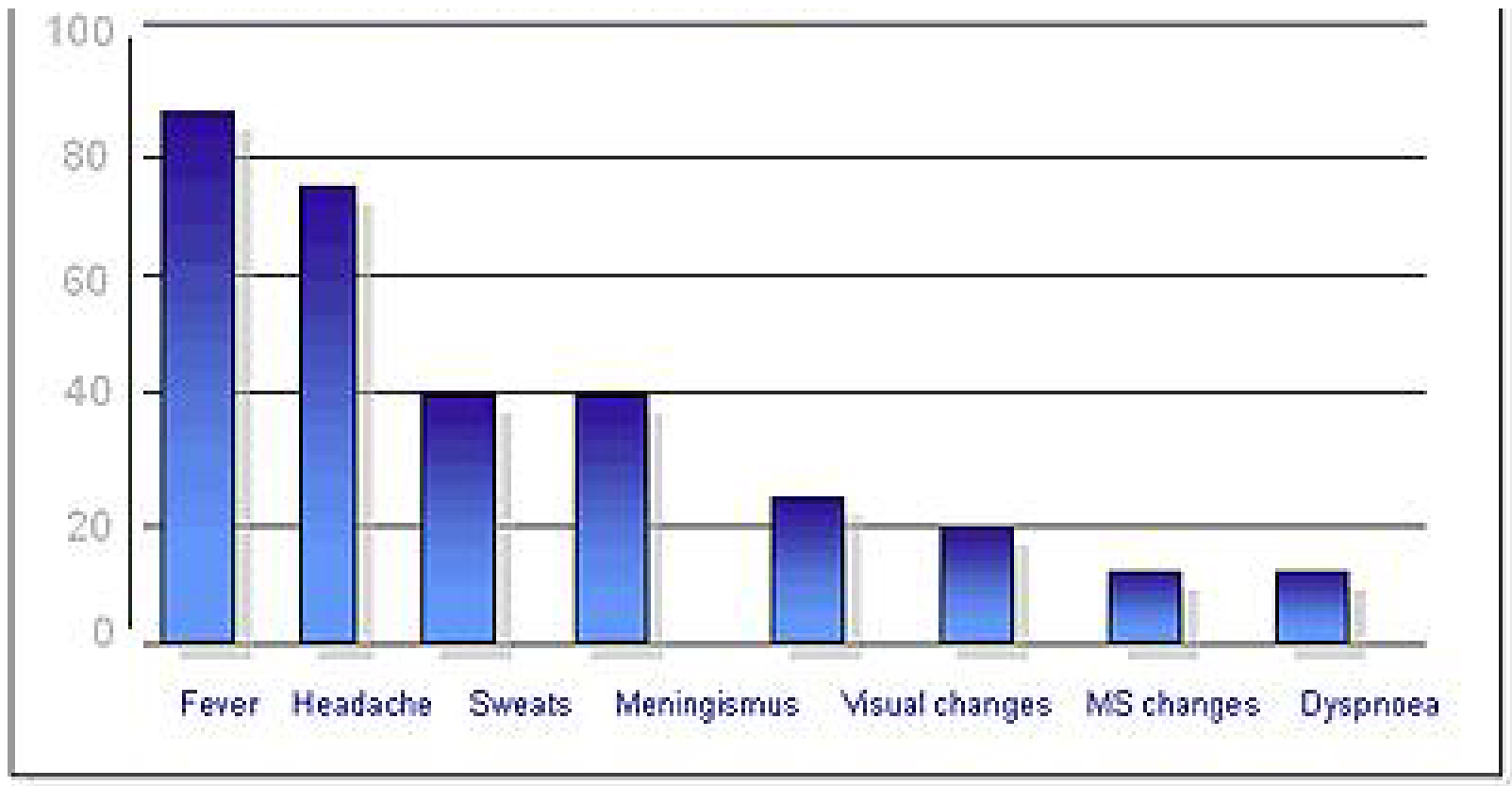

Cutaneous cryptococcosis



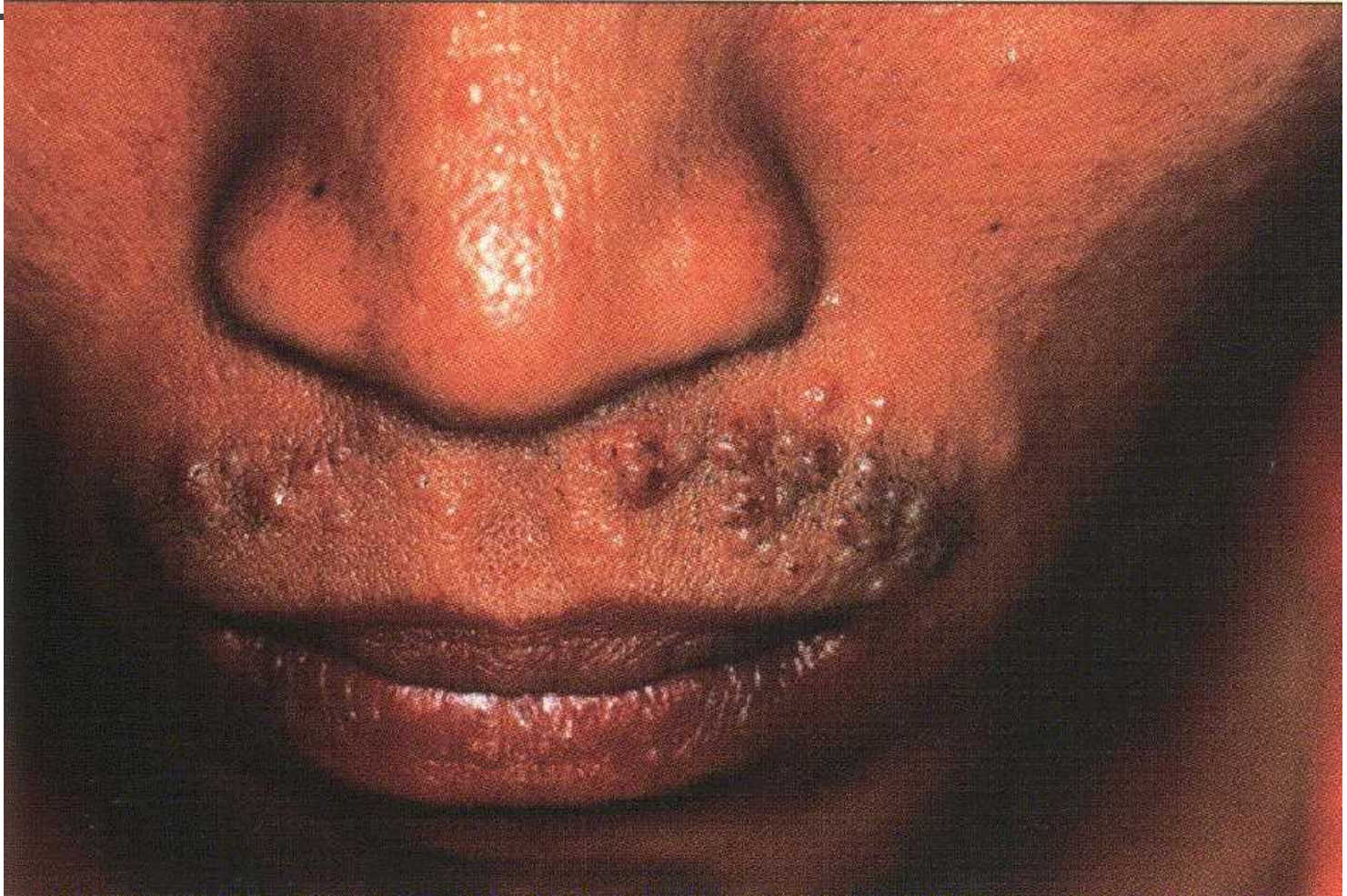

16/2/06

dennis rubel RTC



Diagnosis of cryptococcosis

- CSF: mildly elevated protein, normal or slightly low glucose, a few lymphocytes, and numerous organisms
- Cryptococcal antigen is almost invariably detectable in the CSF at high titer
- Opening pressure is elevated in up to 25%: important prognostic and therapeutic implications



Cryptococcal Meningitis

Lab Investigations

- Gold standard for crypto meningitis: +ve CSF culture
- Blood fungal culture is +ve in 66-80% of patients with AIDS vs. 33% of HIV-ve patients
- Extra-neural Crypto diagnosed by tissue exam
- CT scan (done for exclusion of SOL e.g. toxoplasmosis or lymphoma)
 - shows brain atrophy and ventricular enlargement. Rarely mass lesions seen



Diagnosis of cryptococcosis

- Cryptococcal antigen in the serum is highly sensitive and specific for *C. neoformans* infection
- Positive serum cryptococcal antigen titer >1:8



Cryptococcal Meningitis

Treatment of acute infection

Drug(s) of first choice:

- Amphotericin B 0.7 mg/kg/d IV +/- flucytosine 100 mg/kg/d x 10-14 days
- then fluconazole 400 mg bid x 2 days, then 400 mg/d x 8-10 wk or itraconazole 400 mg/d x 8-10 wk

• Alternatives:

- Fluconazole 400 mg/d x 6-10 wk
- Itraconazole 200 mg tid x 3 days, then 200 mg bid x 6-10 wk
- Fluconazole 400 mg/d plus flucytosine 100 mg/kg/d x 6-10 wk

Cryptococcal Meningitis

Suppressive therapy

- Drug of first choice: Fluconazole 200 mg up to 400 mg/day
- Alternatives:
 - Amphotericin B 0.6-1 mg/kg 1-3x/wk
 - Itraconazole 400 mg/d or 200 mg oral suspension/d

Prophylaxis (CD4 <50)

- Drug of first choice: Fluconazole 200 mg/d
- Alternative: Itraconazole 200 mg/d or 100 mg oral suspension/d



Cryptococcal Meningitis

- Patients treated with ARVs and CD4 >100-200/mm³ for ≥ 6 months: discontinue prophylaxis



Cryptococcal meningitis - Other management issues

- Focal neuro signs or obtundation: CNS imaging before LP
- If opening pressure > 250mm H₂O, CSF drainage until <200 or 50% of OP; repeat LP daily until stable
- LP at 2 weeks to see if CSF sterile. If not may need longer induction phase



Cryptococcal Meningitis

Course & Prognosis

- Even in treated patients mortality can be as high as 30%
 - although some series have reduced this to 6% with aggressive therapy
- Baseline factors associated with poor prognosis are:
 - Altered mental status
 - High fungal burden-high CRAG titers, +ve India ink, presence of extra-neural cryptococcal disease
 - Elevated intracranial pressure

Pneumocystis Carinii Pneumonia (PCP)



- ❖ incidence increasing
- ❖ 20% in a local study
- ❖ insidious
- ❖ acute
- ❖ atypical presentations



- Infection when CD 4 < 200 /ul
- Insidious onset illness
- Fever, dyspnoea and cough
- May be asymptomatic
- Extrapulmonary manifestations



Clinical features of PCP

- Insidious onset illness
- Symptoms may be present for weeks
 - Fever, DOE, cough, haemoptysis rare
 - 6-7% asymptomatic
- Occasionally presents as acute fulminant infection
- Signs
 - Tachypnoea and fever common
 - Rales and rhonchi in only 30-40%



Laboratory features

- LDH reflects disease severity
- Advanced immunosuppression
 - $CD4 < 200$
- Hypoxia common but may be absent



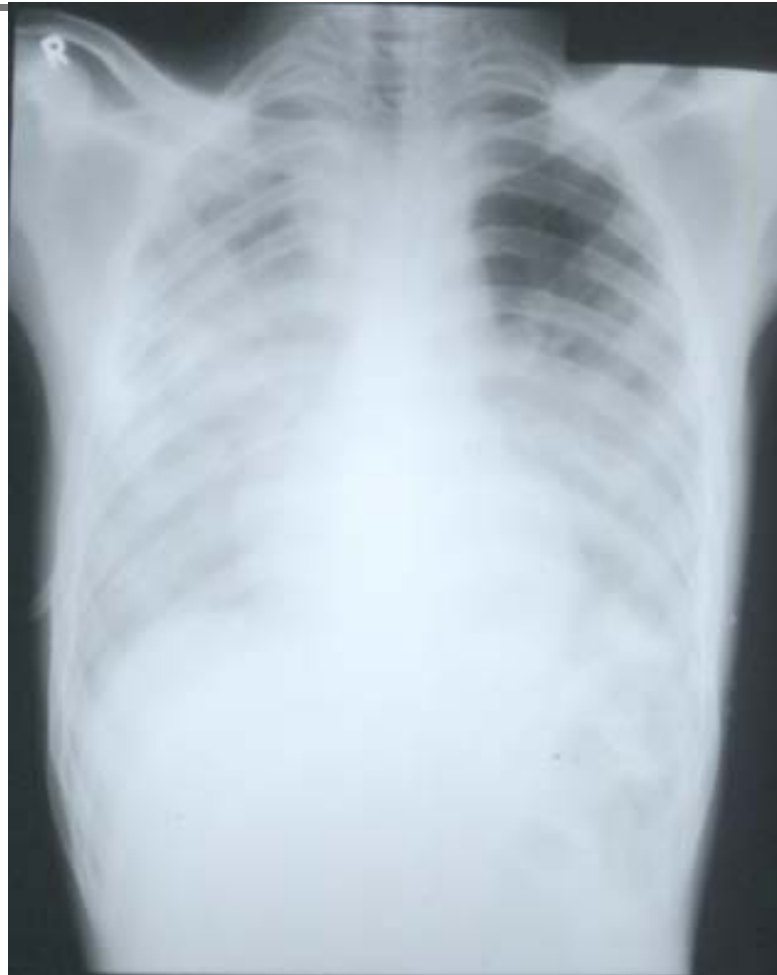

16/2/06

dennis rubel RTC

Diagnosis of PCP

- Need a sensitive, reliable and non-invasive tool for early detection and diagnosis
- Standard procedure
 - Induced sputum
 - Bronchoalveolar lavage

- histology



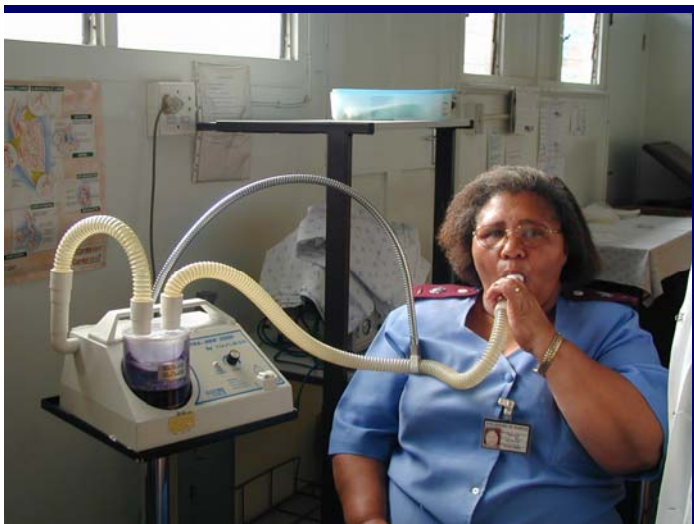

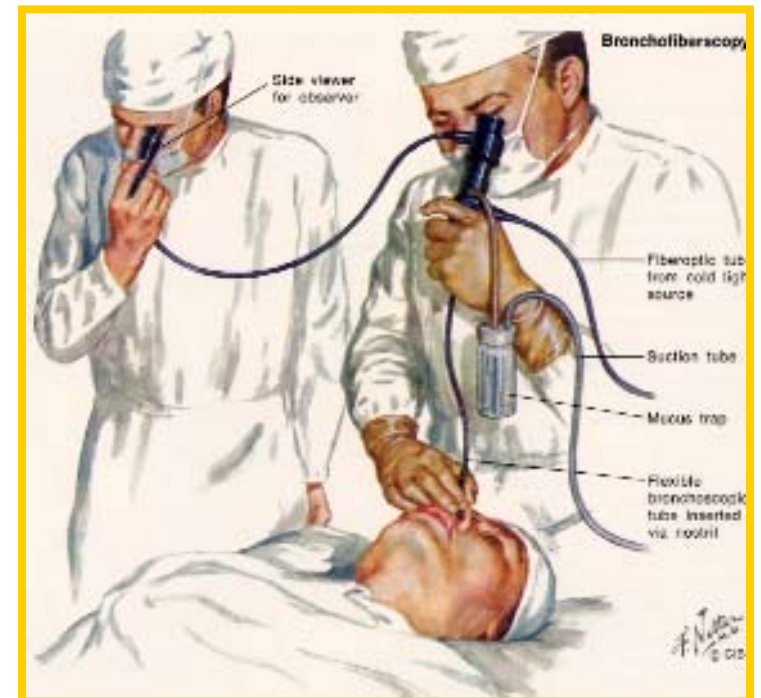

dennis rubel RTC

Treatment of PCP

- Standard treatment
 - First line TMP-SMX 5mg/kg 8 hourly X 21 days
 - Adjunctive corticosteroids
 - Prednisone
 - 40mg twice daily X 5 days
 - 40mg daily X 5 days
 - 20mg daily X 11 days

Pneumocystis carinii Pneumonia

- **General rule:** start presumptively based on initial evaluation and workup
- **Preferred TMP-SMX**
 - TMP 15mg/kg/day + SMX 75mg/kg/day po or IV in 3-4 divided doses
 - Can be given po (4 QID)
 - Treat for 21 days
 - Intolerance to TMP-SMX in 25 to >50% (rash, fever)





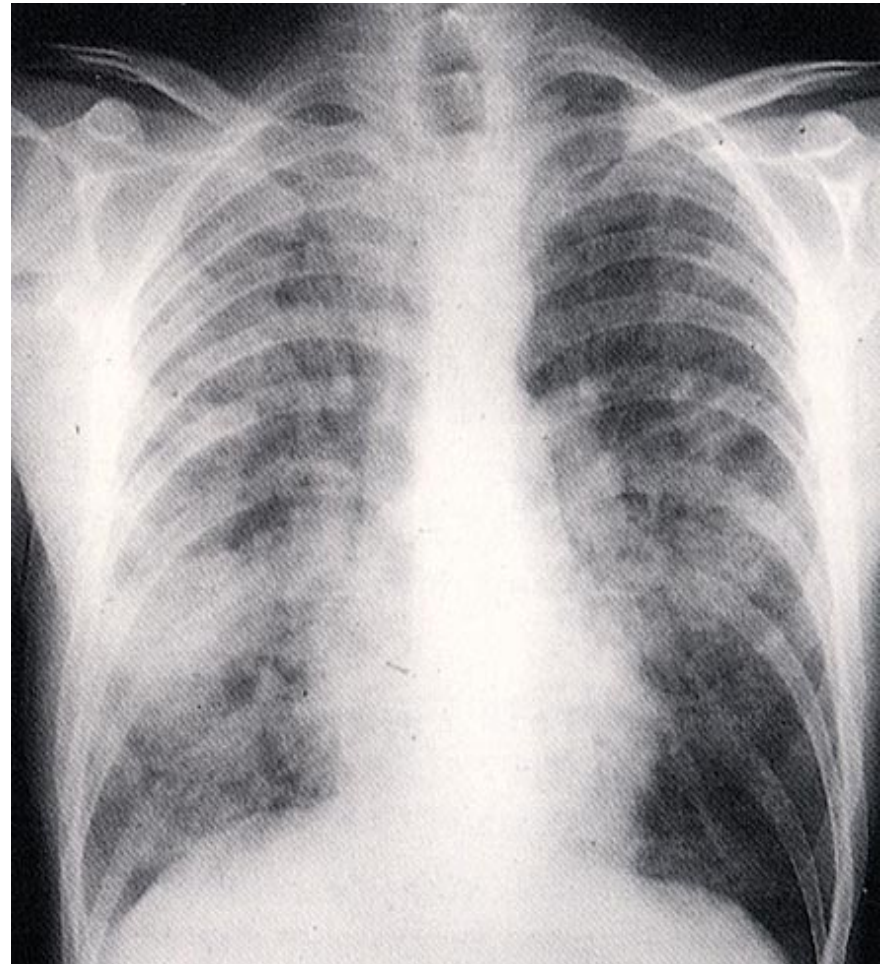

Role of corticosteroids in PCP

- Improved short-term mortality and progression to respiratory failure with moderate/severe PCP
- Adverse events: exacerbation of thrush, herpes (common); also steroid psychosis (rarer)



Alternatives for PCP therapy

- For mild-moderate PCP ($pO_2 \geq 70$):
 - Clindamycin + primaquine
 - TMP + dapsone
 - Atovaquone
 - Comparative trial (ACTG 108) found TMP-SMX, TMP-dapsone, clinda-primaquine equally effective¹

1. Safrin et al, Annals Int Med, 1996



Prophylaxis

- TMP/SMX
 - 1 ds tablet daily or 3 X weekly

- Alternatives
 - Dapsone 100mg daily
 - Aerosolized pentamidine 300mg monthly
 - Atovaquone 1500mg daily



Discontinuing prophylaxis

- 2 trials confirm safety of discontinuing prophylaxis on HAART - *Lopez et al 2001 (NEJM), and Ledergerber et al 2001 (NEJM)*
 - CD4 >350 (? 200)
- Should not be stopped if:
 - Oral candidiasis
 - Ongoing weight loss
 - Corticosteroid or cytotoxic treatment
- Close monitoring of CD4 required



Other issues in PCP management

- When initiating PCP therapy, expect patient's respiratory status to worsen before it improves
- If sudden decompensation, R/O pneumothorax
- G6PD deficiency - may not tolerate high dose TMP-SMX, dapsone or primaquine
- Sulfa resistance - amino acid mutations in sulfa target enzyme associated with increased rate of prophylaxis failure¹ and poor response to treatment²

1. Kazanjian, et al. AIDS 1998

2. Huang, et al. 6th CROI 1999



Toxoplasma gondii

- Organism
 - *Toxoplasma gondii*, a protozoa
- Epidemiology and route of infection
 - Seroprevalence rate is 30% in USA compared with 90-100% in France and developing nations
 - Ingestion of oocysts or tissue cysts leads to the release of organisms which mature into tachyzoites which disseminate and then persist in the CNS or extraneural tissues as tissue cysts
 - Immunosuppression allows for the development of trophozoites from the tissue cysts leading to disease

Toxoplasma gondii





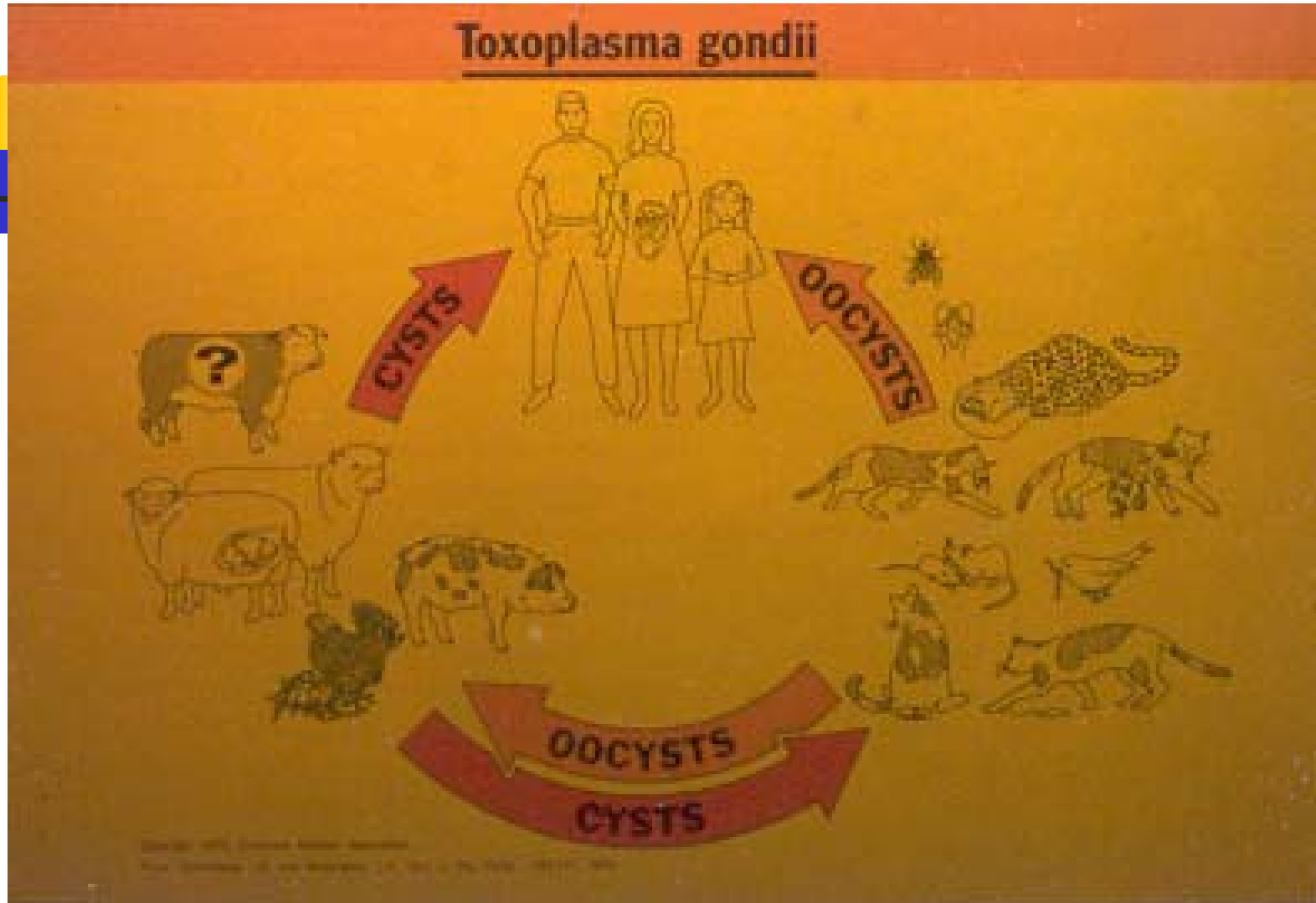

Toxoplasma gondii

Diagnosis

- Serology (ELISA) is positive in over 95% of patients with Toxoplasma encephalitis
- MRI or contrast enhanced CT scans typically show multiple enhancing lesions in the gray-white matter junction, white matter or basal ganglia
- Definitive diagnosis requires brain biopsy but a presumptive diagnosis can be made given a characteristic presentation and response to anti-Toxoplasma therapy

Cytomegalovirus (CMV)

- Causes retinitis, GI disease, pulm dx and CNS disease syndromes
- Drugs used to treat CMV
 - Ganciclovir IV
 - Valganciclovir po
 - Foscarnet IV
 - Cidofovir IV





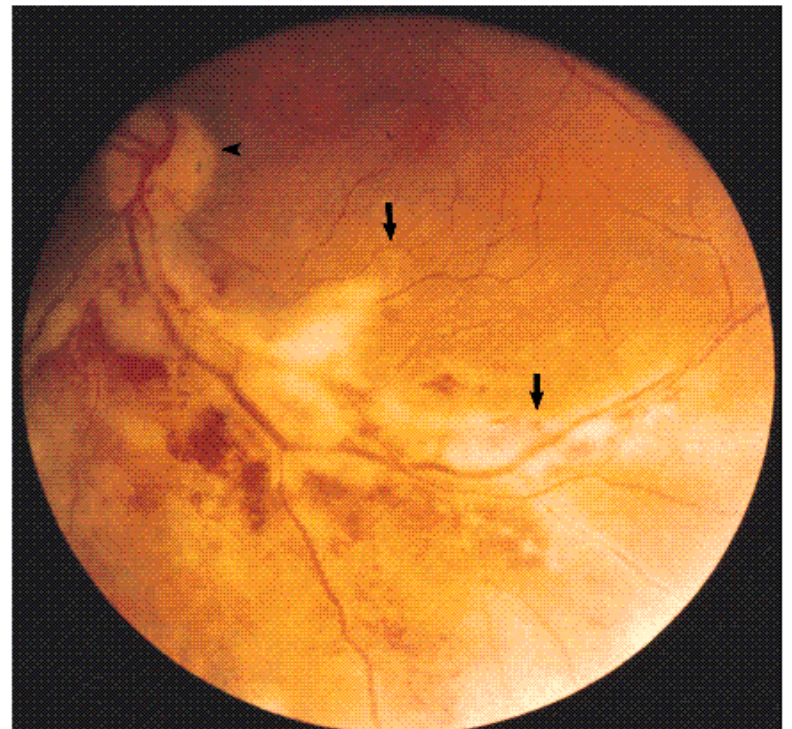

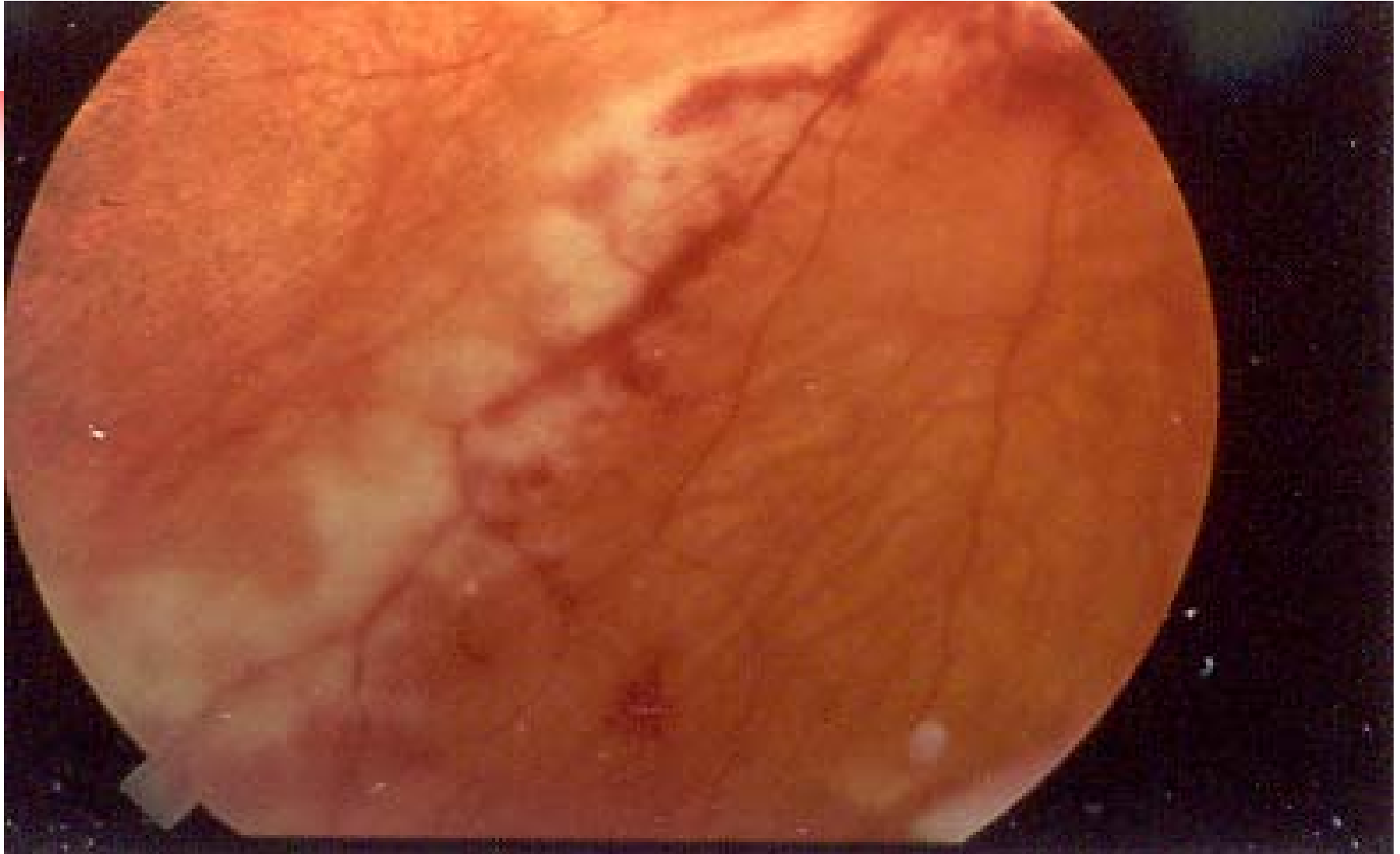

16/2/06

dennis rubel RTC



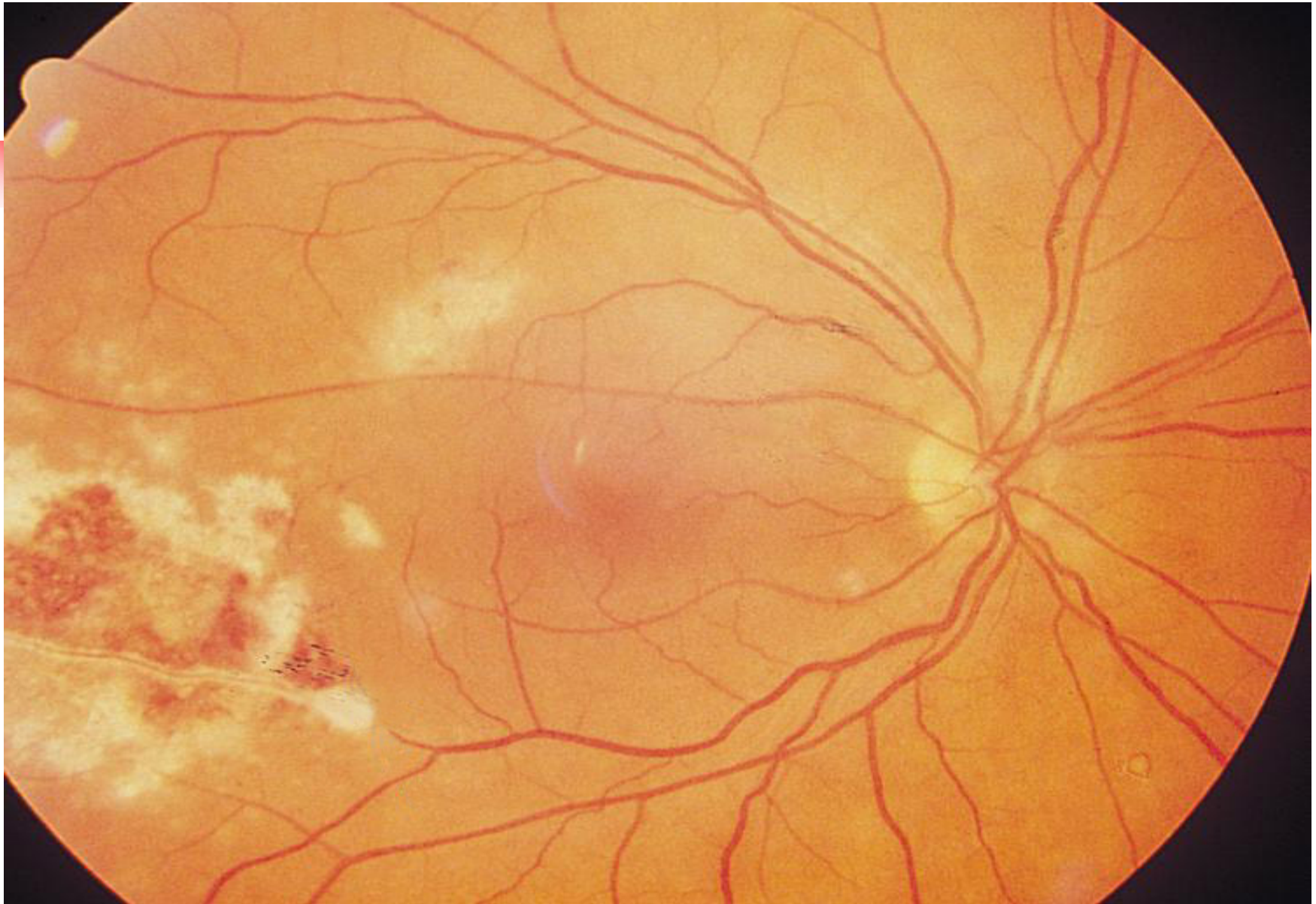

16/2/06

dennis rubel RTC



Clinical Presentation

- member of the herpes virus family
- $CD4 < 100$
- Encephalitis; fever, mental status changes, headache, seizures and focal neurological signs



CMV Diagnosis

- Retinitis: by examination (pattern recognition)
- Gastrointestinal disease: Characteristic histopathology
- CNS disease: Periventricular or ependymal enhancement on MRI or CT scan in encephalitis or ventriculoencephalitis
- PCR of CSF very sensitive and specific

Herpes Zoster (Shingles)

- Dangerous if infection involves eye area (V1) or is disseminated (multiple dermatomes)
- Complications: scarring, post-herpetic neuralgia
- Treatment: high dose oral acyclovir, valacyclovir, or famciclovir
- Intravenous acyclovir for disseminated or severe disease
- Treat for at least 7 d (until lesions crust)





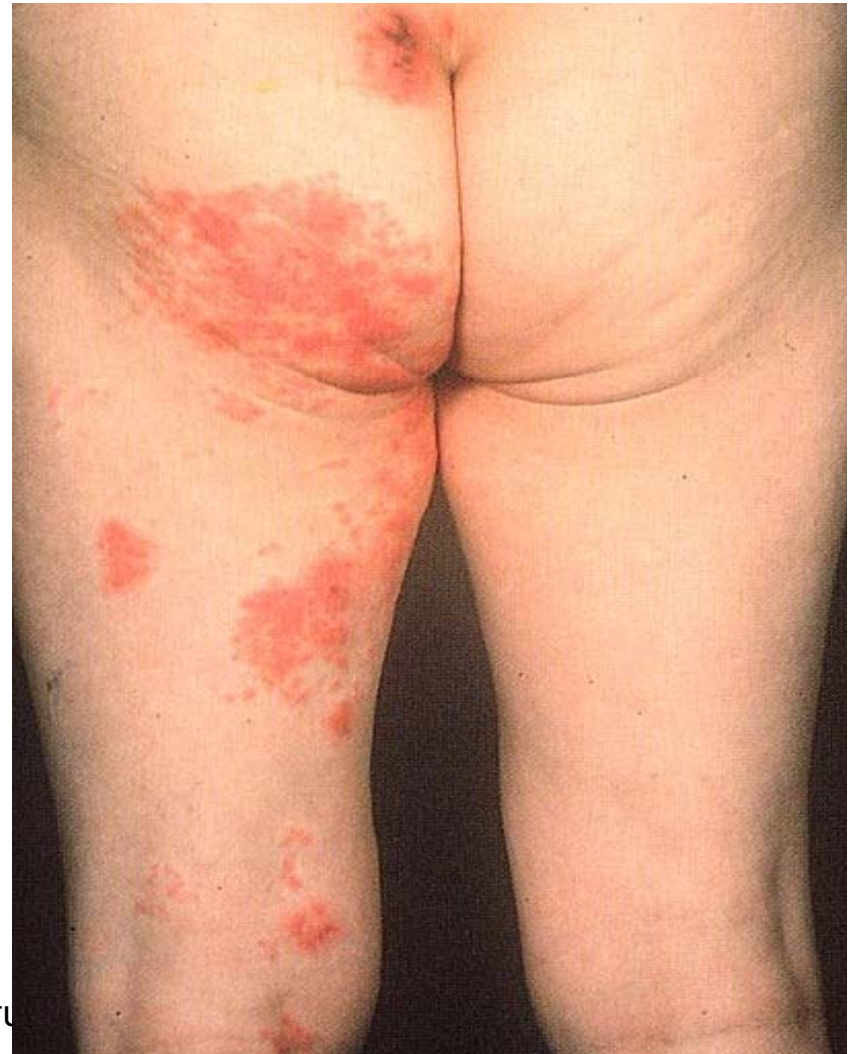

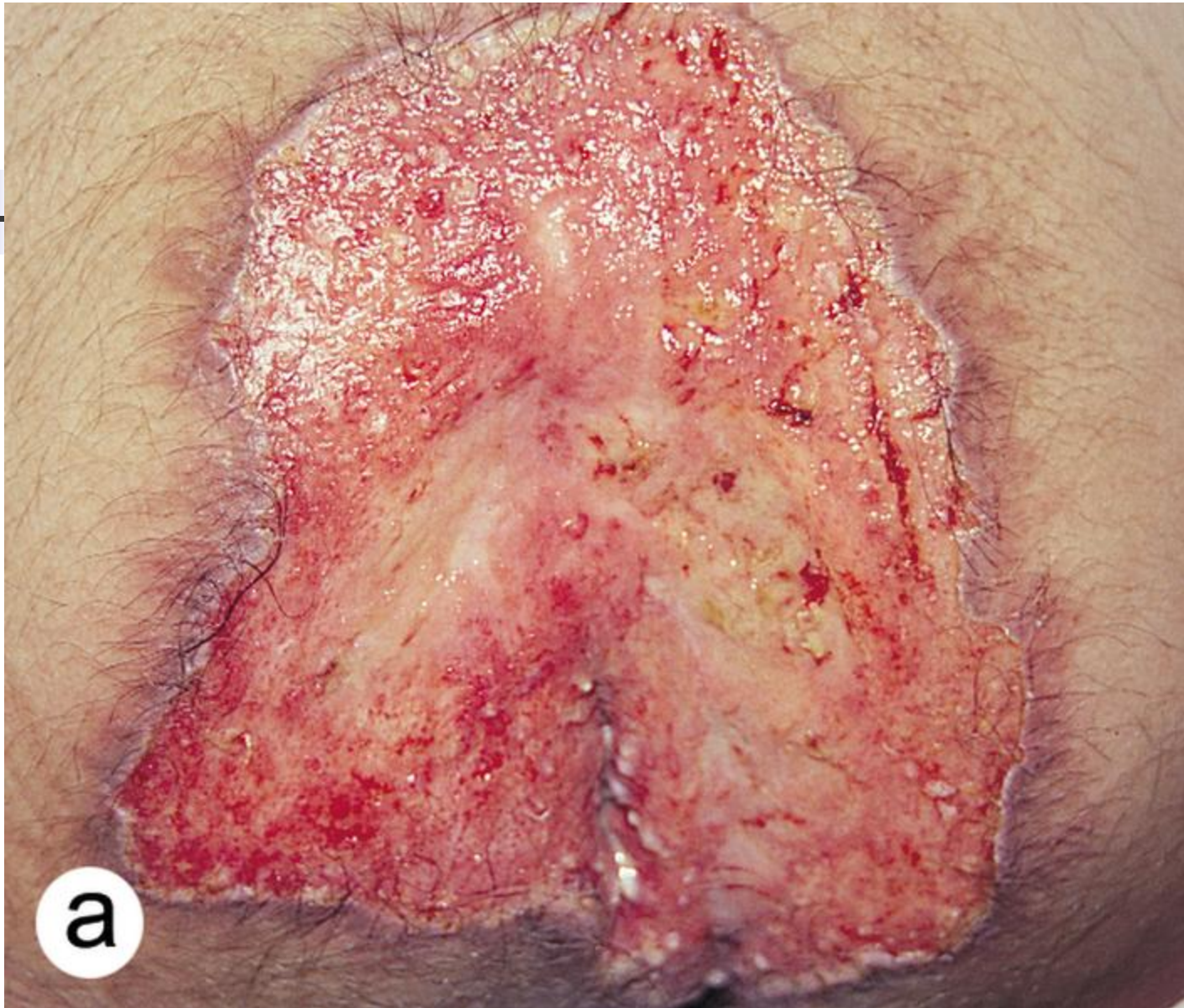

16/2/06

dennis rubel RTC



Herpes Simplex Virus (HSV)

- Patient given Acyclovir 400 mg 3 times daily for one week



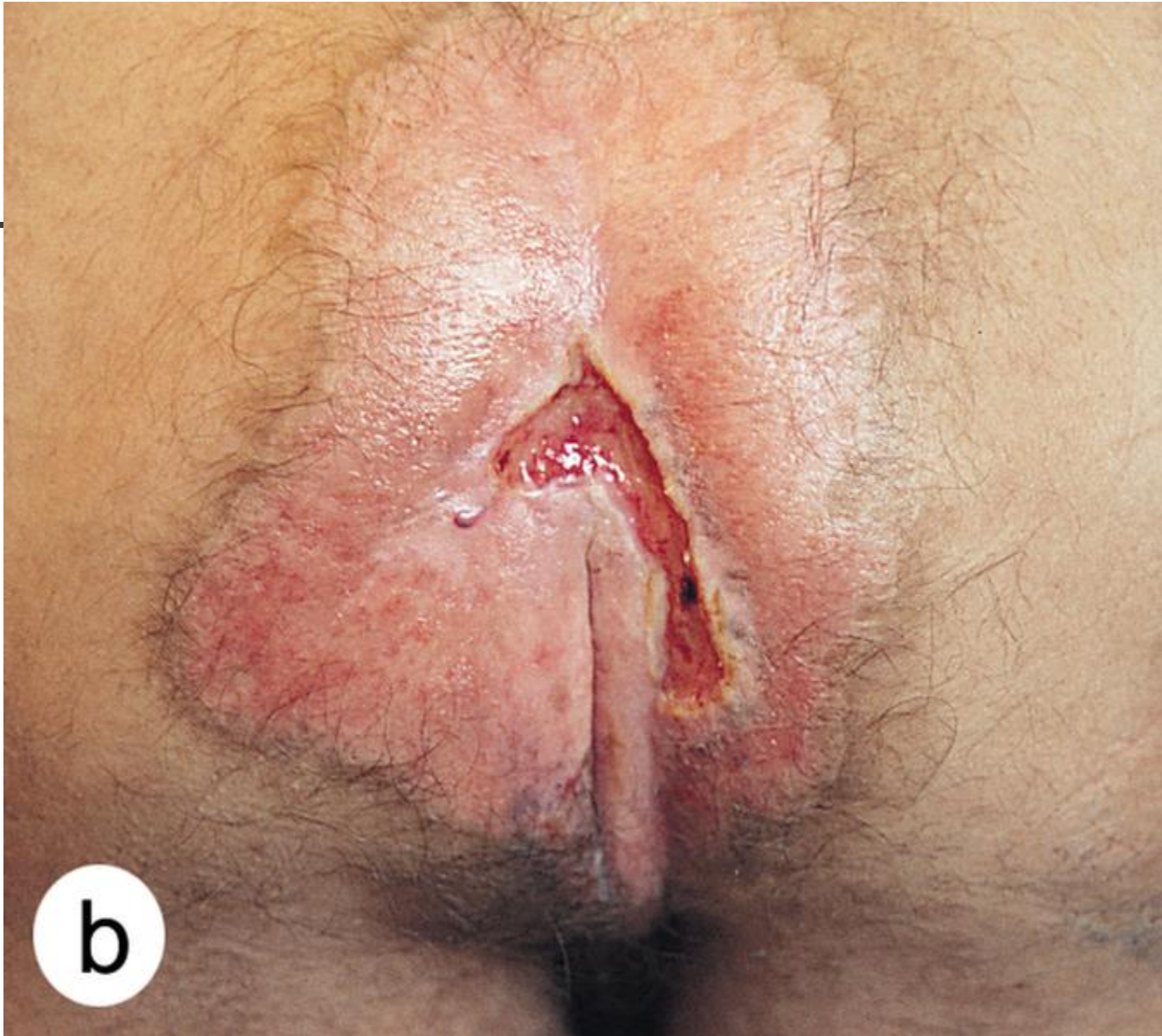

16/2/06

dennis rubel RTC



Diarrhea

- Common problem
- Many possible causes, including pathogens found in non-HIV setting
 - Salmonella, Shigella
 - Parasitic infections (Giardia, Entamoeba histolytica)
- Cause of wasting
- Investigate vs empiric treatment
 - Flagyl 400mg tds x 10 days
 - Ciprobay 500mg bd x 7 days



Diarrhea due to Protozoan Infections

- *Cryptosporidium*
- *Microsporidium*
- *Isospora*

Cryptosporidiosis



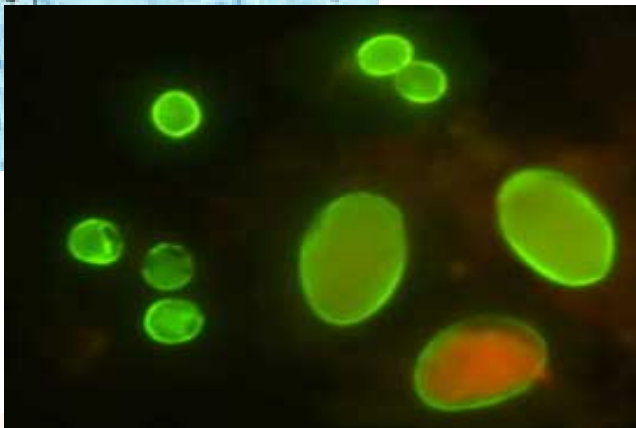

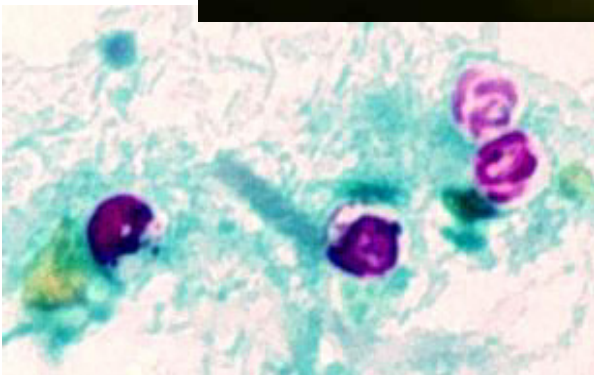

- Best treatment is ARVs
- Control of symptoms
 - Bulk stool with supplements
 - Anti-diarrheal agents

DPD www.cdc.gov

Chen et al, NEJM, May 2002

dennis rubel RTC

Microsporidiosis

- ARVs best treatment
- Albendazole 400-800mg po BID x ≥ 3 wks (*Septata intestinalis*)
- Fumagillin (NEJM 2002)
- Symptomatic treatment with nutritional supplements and antidiarrheals
- Only anecdotal benefit with itra, fluc, atavoquone, metronidazole



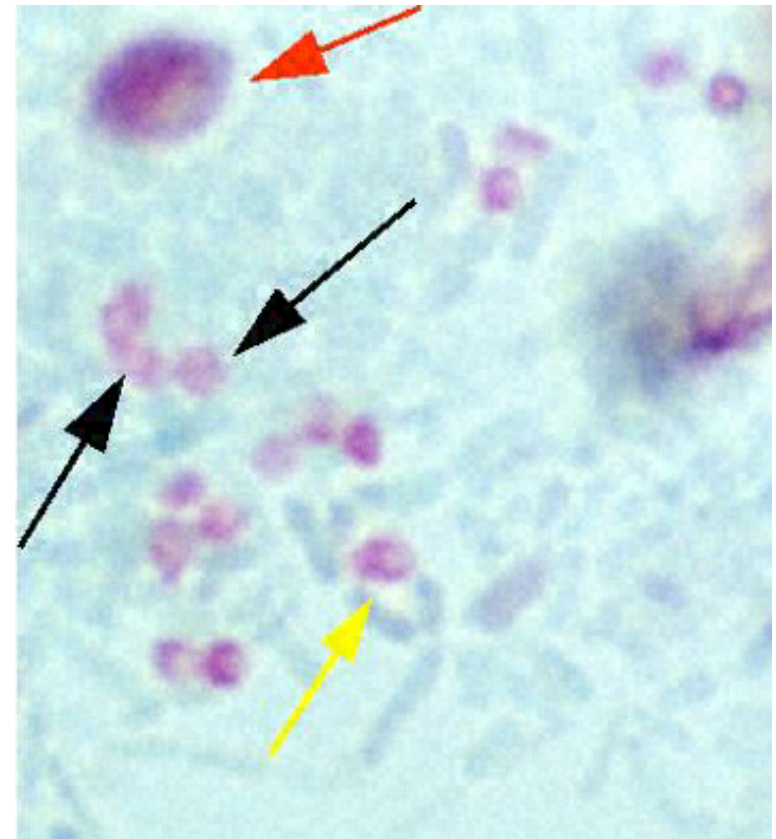

Isosporiasis



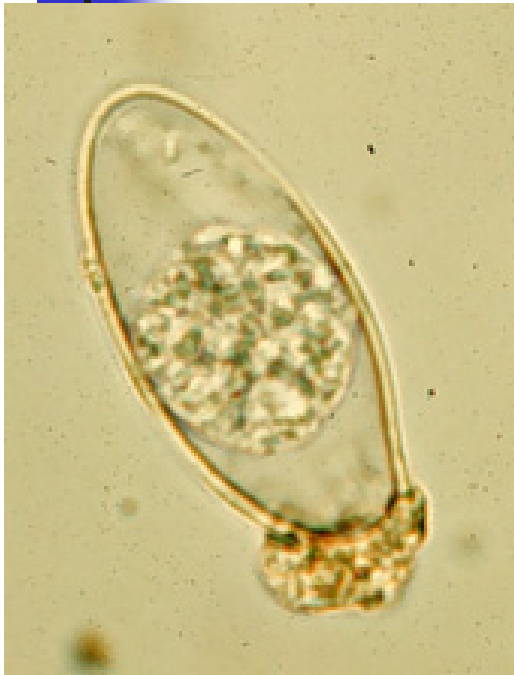

- Preferred
 - TMP-SMX 2 DS po bid
 - Treat for 2-4 wks
- Alternative
 - Pyrimethamine + folinic acid
 - 4 wks
- Suppressive
 - TMP-SMX 1-2 DS/d
 - Pyrimethamine +sulfadoxine